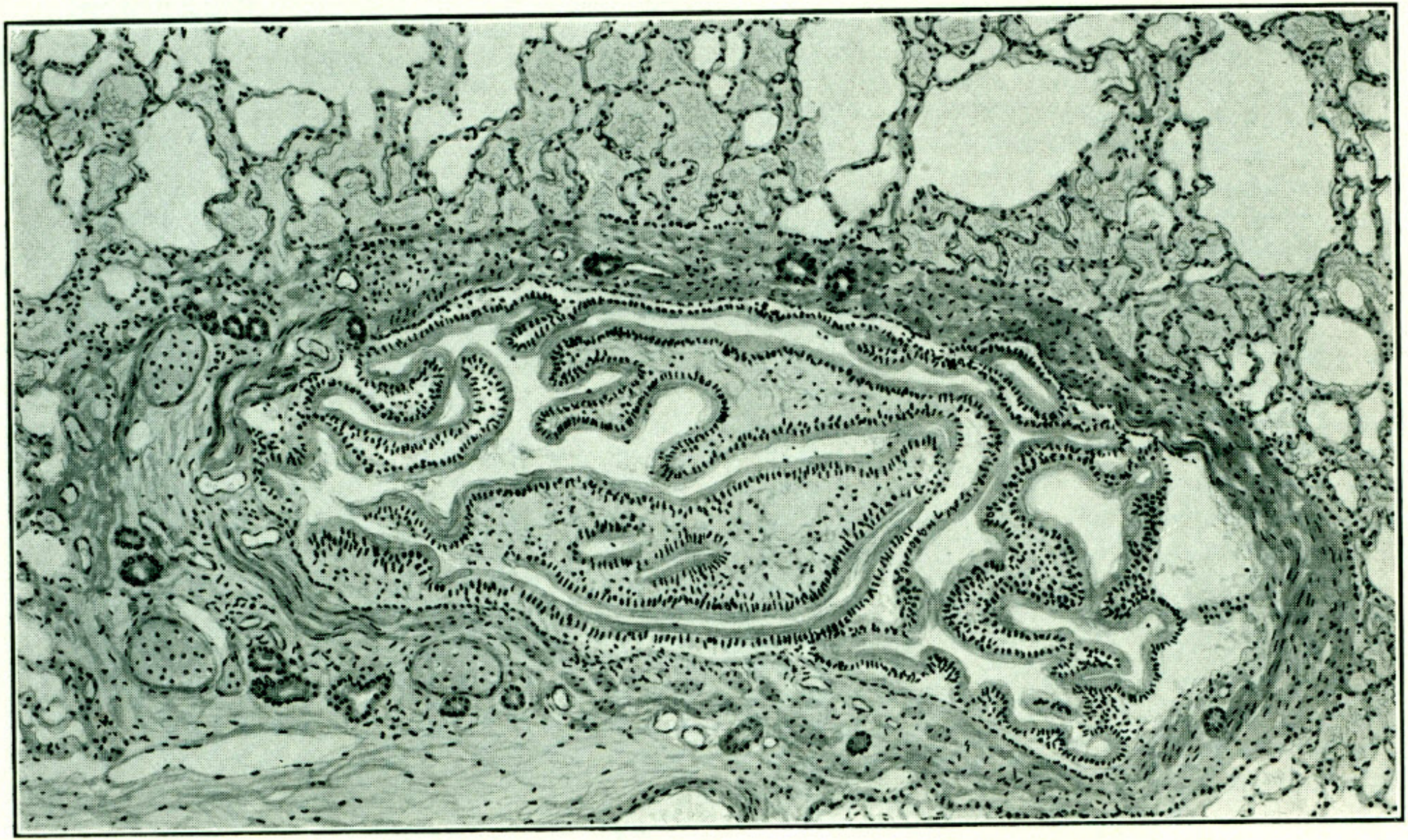

FIG. 49.—Bronchus plugged with sloughs of "cooked" epithelial lining. The cytoplasm of the cells is quite homogeneous and hyalinized