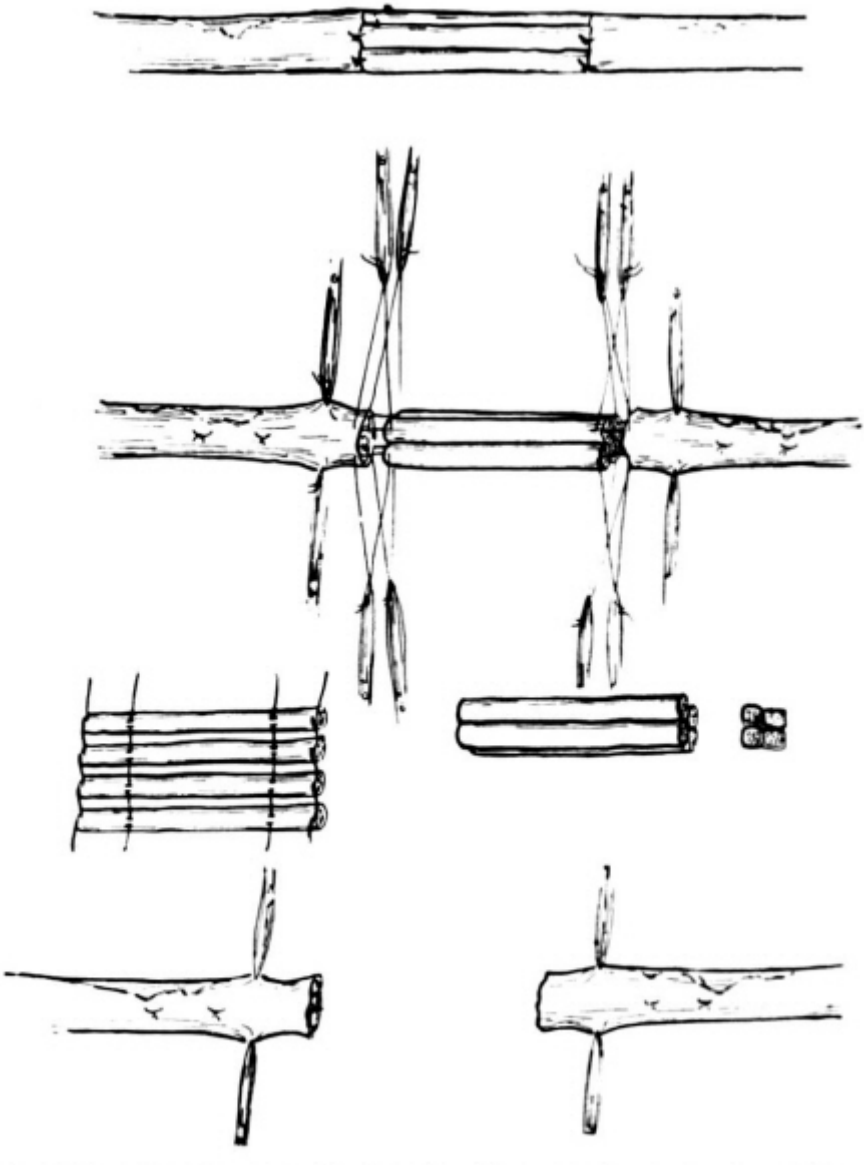

FIG. 150.—Bundle or "cable" graft, using an autosensory nerve for repair of the defect. (Ney. *Annals of Surgery*, 1921)