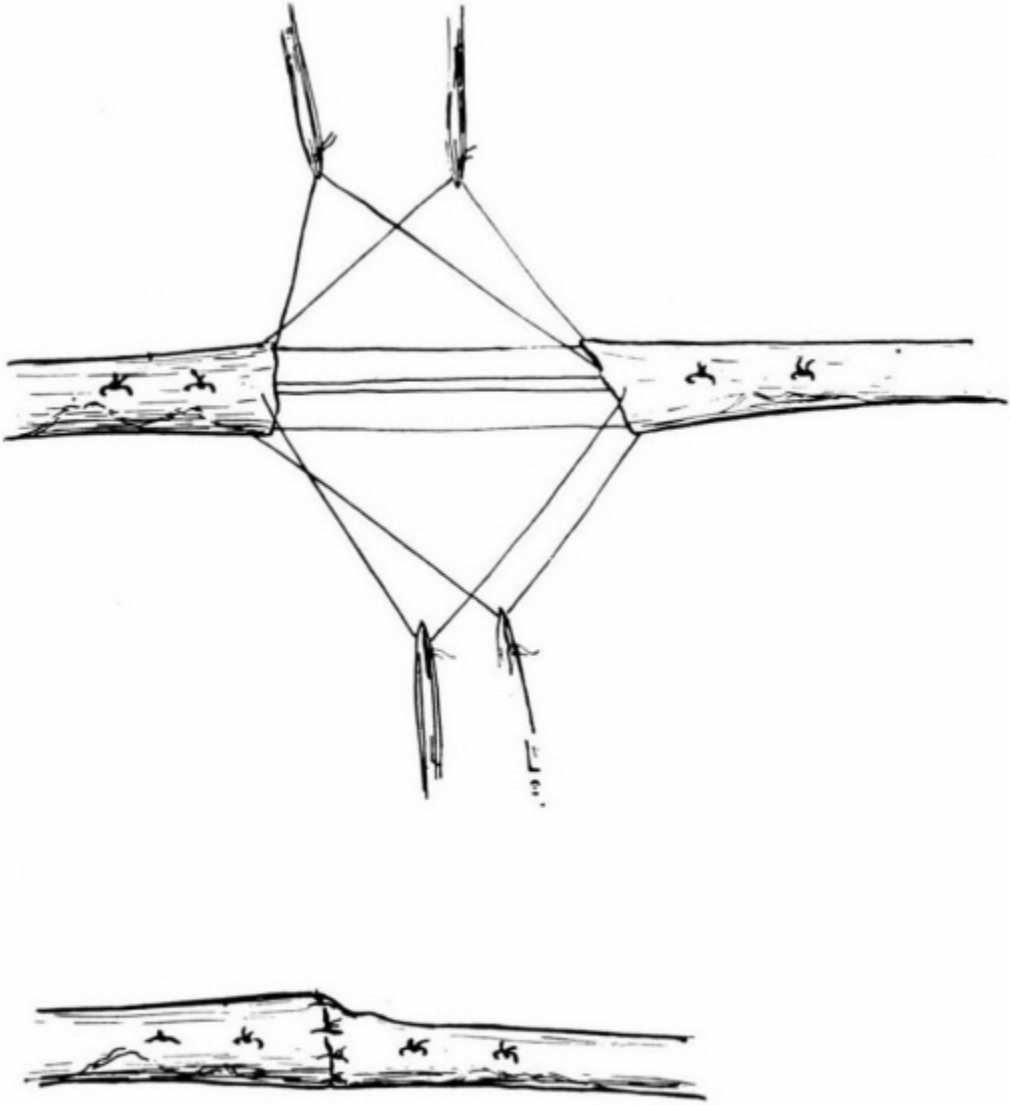

FIG. 159.—Diagonal section of distal segment where it is smaller than proximal segment, for the purpose of securing accurate sheath approximation. (Ney. *Annals of Surgery*, 1921)