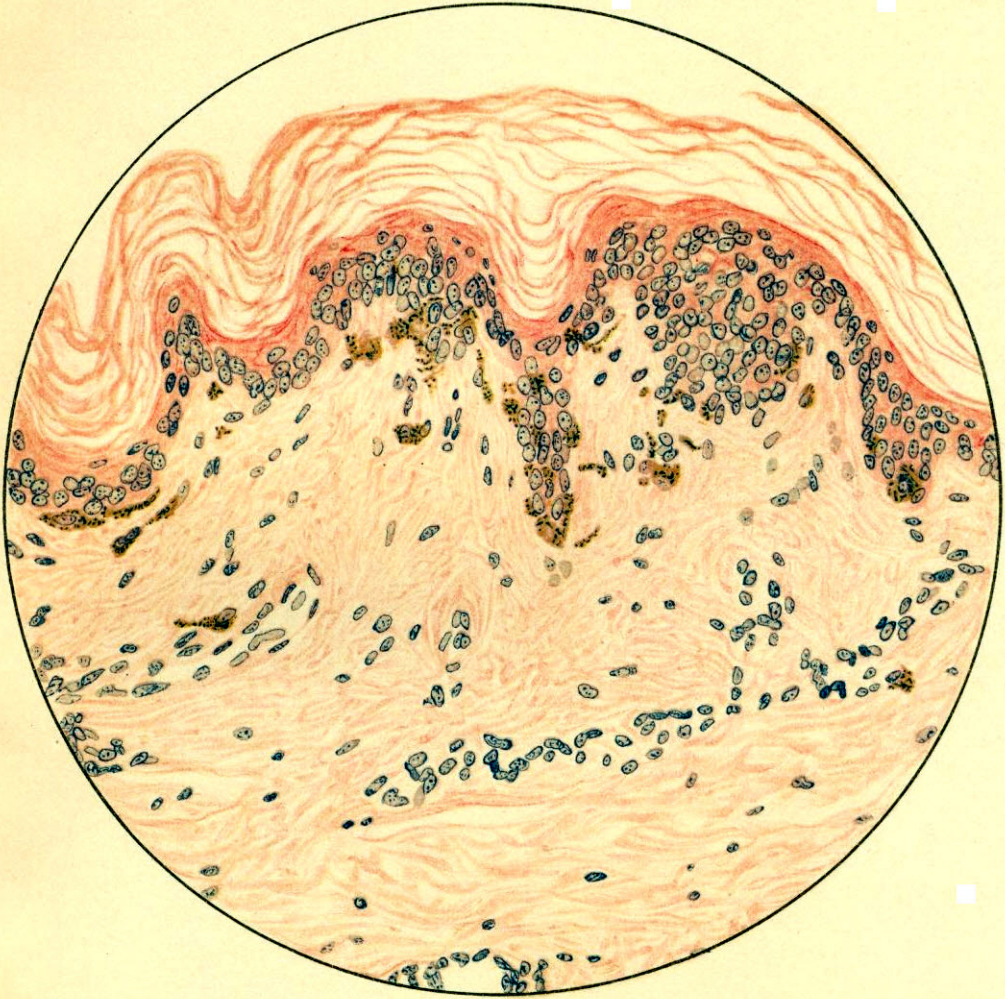

A. HOEN & CO. LITH. BALTIMORE

CASE 86. MUSTARD GAS BURN OF SCROTUM, 18 DAYS' DURATION. HYPERKERATOSIS, HYPERPIGMENTATION, WITH IRREGULAR DISTRIBUTION OF PIGMENT, CHROMATOPHORES IN CORIUM.